

World Journal of Pharmaceutical and Life Sciences **WJPLS**

www.wjpls.org



SJIF Impact Factor: 6.129

MANAGEMENT OF PILONIDAL SINUS BY KSHARA SUTRA TREATMENT: A CASE **STUDY**

Roja S. R.1* and Shailaja S. V.2

¹PG Scholar, Dept of Shalyatantra, Sri Kalabairaveshwara Swamy Ayuryedic College Hospital and Research Center, Bengaluru.

²Professor, Dept of Shalyatantra Sri Kalabairaveshwara Swamy Ayurvedic College Hospital and Research Center, Bengaluru.

*Corresponding Author: Roja S. R.

PG Scholar, Dept of Shalyatantra, Sri Kalabairaveshwara Swamy Ayurvedic College Hospital and Research Center, Bengaluru

Article Received on 22/04/2023

Article Revised on 12/05/2023

Article Accepted on 02/06/2023

ABSTRACT

Pilonidal sinus is a worldwide problem found commonly in young hirsute^[1] men. Pilonidal Sinus has become a challenge to most of the surgeons due to its recurrence. This is commonly found in drivers and in sedentary workers. Due to constant sitting there is exertion on post anal region where the pits pull the hair inside the body to cause pilonidal Sinus. The most commonly used surgical techniques for this disorder include excision and primary closure, excision with reconstructive flap. How ever the risk of recurrence of developing an infection of the wound after operation is high. Also the patient requires longer hospitalization and the procedure is expensive. There is a similarity between Shalyaja Nadivrana described in Sushrutha Samhitha and Pilonidal sinus. Sushrutha has advocated a minimally invasive para-surgical treatment viz, Ksharasutra procedure for Nadi Vrana. [2] Hence this therapy was tried in Pilonidal sinus and described in this case report.

KEYWORD: Pilonidal sinus, *Shalyaja Nadivrana*, *Ksharasutra*.

INTRODUCTION

Pilonidal sinus is a sinus track which commonly contains hair.It occurs under the skin between the buttocks (the natal cleft) at a short distance above the anus. The sinus track goes in a vertical direction between the buttocks. Most cases occur in young male adults. The origin of Pilonidal disease^[3] is not fully understood, although hormonal imbalance, presence of hair, friction and infection are often Implicated. The most commonly used therapy is surgery. [4] including wide *Shalyaja Nadi* Vrana is a type of Nadi Vrana explained by Acharya Sushrutha as a complication of Vrana Shopha. It persists due to presence of Bala and Puva entering into twagadi dhatus, eventually leading into a Nadi Vrana. [2]

Shalyaja Nadi vrana is identified by the presence of Shalya (foreign body) which is agantuja and gets lodged within the body and is invisible. Due to which there will be haemangenous frothy discharge, some- times hot in nature. The discharge varies from minimum to maximum and is associated with mild to moderate pain. Here, the Gati (movement) of the Shalva is very slow, as the foreign body gets lodged in the tissue rather than floating, it is difficult to remove hairs. So, the sinus will heal slowly. Shalyaja Nadi vrana is Kashta sadhya. Nadi Vrana is also indicated among Chedya, Bhedya and Aharana yogya vyadhis as extraction of foreign body is required in Nadi Vrana. Acharva Sushrutha has indicated the use of Kshara sutra in Nadi Vrana in the patients who are emaciated, timid and located at the Marma sthanas^[5]Acharya Sushrutha has advocated a very unique, min- imally invasive technique i.e. Kshara Sutra in the management of Shalyaja Nadi Vrana. Kshara Sutra is minimally invasive as it does not alter any anatomical structure. No hospitalization is required, and it is a simple OPD based procedure. So Apamarga Ksharasutra was tried to treat the disease in the present

CASE REPORT

A 23 Years old male was apparently normal 2 months back. Patient's nature of work includes travelling of long distance in two- wheeler vehicle for about 60 km per day. Patient started experiencing pain and discomfort in the natal cleft region during the travel. When patient selfexamined he noticed painful swelling in the natal cleft region. Patient neglected the condition and didn't take any treatment thereafter. The swelling gradually increased in size and pus discharge was noticed after a week, which was more at night. The pain was throbbing in nature and persisted almost throughout the day and was relieved on pus discharge and sitz bath. Patient had

www.wjpls.org 87 Vol 9, Issue 6, 2023. ISO 9001:2015 Certified Journal

soiling of clothes due to pus discharge which was foul smelling. Hence, he has approached *Shalyatantra* OPD of SKAMCH & RC on 16/8/2022 for the above complaints.

 On local examination, 3 openings were noted. First 2 openings seen in the midline of sacrococcygeal junction. Third opening seen slightly above the

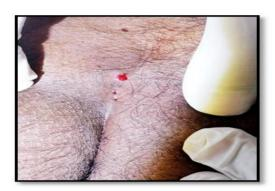

Intervention:

Poorva karma (Pre-operative procedures

Pre-operative investigations were done. Written consent obtained. Part preparation was done at the natal area. Part preparation was done at the natal area. Inj. Xylocaine-2%, test dose given and no allergic reactions were observed.

Pradhana karma (Operative procedure)

Under ASP, Patient was taken in a prone position. Part painting was done with betadine solution.Inj.Xylocaine-

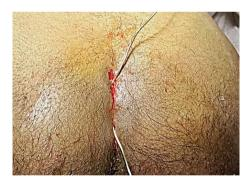

Paschat karma (Post-operative procedure)

- Inj. TT 0.5 cc IM Stat
- Inj. Dynapar AQ IM stat
- Tab Taximo 200mg 1-0-1(A/F)

- second opening. Purulent blood mixed pus discharge noted from third opening
- Probing done through third opening in the least path of resistance. It passes downwards traversing 2nd and 1st opening and slightly below it for a length of about 5cm.
- Pus discharge was noted on withdrawal of the probe.

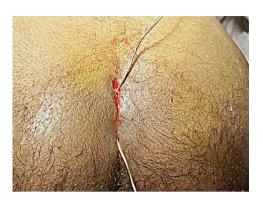

2% was infiltrated around the sinus tract.

Probing was done (copper probe was used) through the 3rd opening towards the least path of resistance which was directed downwards towards the openings of two and one.

The sinus tract was extending beyond the first opening. A small incision was given where the tip of the probe was felt at the end of sinus tract, followed by Primary threading done.

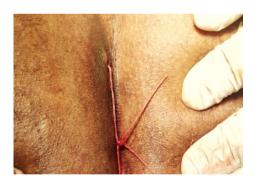

 Advised to come for Kshara sutra ligation on 10/09/2022 followed by thread changing after 1 week for simultaneous cutting and healing of the tract.

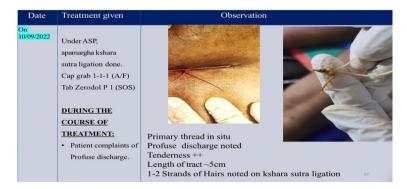

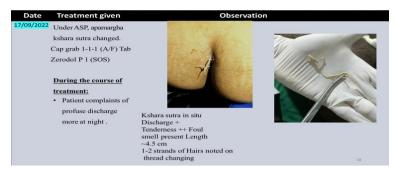

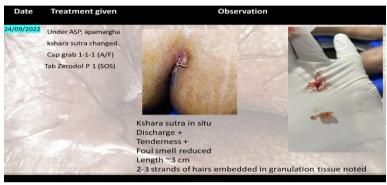

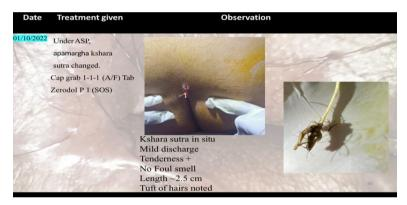

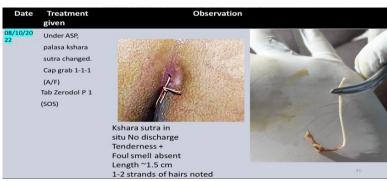

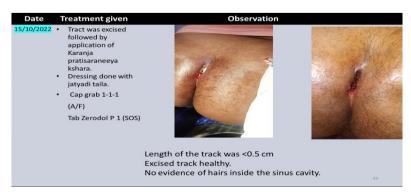

www.wjpls.org Vol 9, Issue 6, 2023. ISO 9001:2015 Certified Journal 89

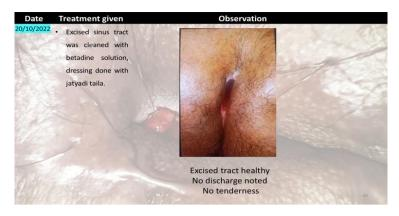

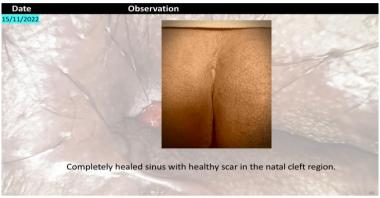

DISCUSSION

This minimally invasive procedure Kshara sutra has good potential in the management of Pilonidal sinus. It minimizes the rates of complications and recurrence and enables the patient to resume work and normal social activities as early as possible. It is an acceptable treatment to the patient in terms of cost of treatment, extent of discomfort, impact upon body image and self esteem.

CONCLUSION

Kshar Sutra ligation therapy in the management of Pilonidal sinus has proved boon for the humanity. It is effectively substituting the modern surgical procedures. Kshara sutra works by gradual chemical excision of the Pilonidal sinus with simultaneous healing. Early ambulation of patient even after the procedure is possible as it is a minimal invasive procedure. During application the best response was seen in reduction of Burning Sensation and Pain. No complications or recurrence have been reported in Kshara sutra therapy in this case study.

REFRENCES

- Maurice BA, Greenwood RK. A conservative treatment of sacrococcygeal pilonidal sinus. Br J Surg, 1964; 51(7): 510–512. DOI: 10.1002/bjs.1800510711.
- Shastry A, ed. Sushruta Samhita of Sushruta, Chikitsa Sthana, Varanasi: Chaukhambha Sanskrit Sansthan, 1993; 81, 17: 29 – 33.

- 3. Somen Das A concise textbook of surgery, 2018;
- 4. RCG Russel N.S. Williams, CJK bulstroade, editors Bailey and Love's short practice of surgery London, Arnold a member of the Holder Headline group, 2000: 26.
- 5. Sushrutha Samhitha by Professor Kevala krishna takrala, Chaukamba Orientals, Varanasi. Chikitsa Sthana, 17: 29.

www.wjpls.org | Vol 9, Issue 6, 2023. | ISO 9001:2015 Certified Journal | 90