

World Journal of Pharmaceutical and Life Sciences WJPLS

www.wjpls.org



LOBULAR CARCINOMA OF THE BREAST, EXPERIENCE OF THE MOHAMMED VI CENTER FOR THE TREATMENT OF GYNECO-MAMMARY CANCERS

Dr. Samhari R.*, Dr Harit A., Dr. Benbouchaib S., Pr. Benbessou, Pr. Ennachit and Pr. Karroumi

Mohamed 6 Centre for the Treatment of Gynecological Mammary Cancers, CHU Ibn Rochd, Casablanca, Maroc.

*Corresponding Author: Dr. Samhari R.

Mohamed 6 Centre for the Treatment of Gynecological Mammary Cancers, CHU Ibn Rochd, Casablanca, Maroc.

Article Received on 12/06/2021

Article Revised on 02/07/2021

Article Accepted on 23/07/2021

SJIF Impact Factor: 6.129

INTRODUCTION

Considered as first cancer in women, the incidence of breast cancer is increasing in Morocco.

Its management has benefited from remarkable progress, from the advent of a conservative treatment to the expansion of the range of adjuvant treatment offered.

Lobular carcinoma is an anatomopathological entity that represents 10% of all invasive carcinomas, which presents originality due to the clinical and mammographic diagnostic difficulty and to its mode of proliferation and dissemination different from infiltrating ductal carcinoma.

We aim through this work a study of the epidemiological characteristics of this type of cancer and the evaluation of its prognosis.

Patients and methods

This is a two-year retrospective study of twenty cases of infiltrating lobular carcinoma collected from January 2017 to December 2018.

Data were carefully collected on data sheets (Figure 1)

RESULTS

On the epidemiological level

The overall incidence was 2.45% of all breast cancers diagnosed during this period at our facility.

The mean age was 55 years, with extremes ranging from 25 to 89 years.

90% of our patients were multiparous, of which 70% were breastfed for 2 years.

Combined oral contraception was used by 41% of patients.

65% of patients were menopausal at the time of diagnosis.

No benign mastopathy was found, and 25% of the cases studied had a history of breast cancer.

Regarding the clinical study

The average consultation time was four months.

The telltale signs were varied

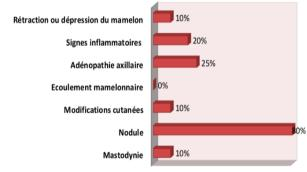

Figure 2: Telltale signs of CLI in our series.

The CLIs were located in the left breast in 55% of cases and bilaterally in 10%, and the QSE in 60% of cases.

20% of the patients had homolateral axillary adenopathy at the time of diagnosis and only one patient had supraclavicular adenopathy.

On mammography, all patients had a suspicious opacity, 40% were associated with microcalcifications and only 25% were multifocal

On breast ultrasound, the signs were varied:

www.wjpls.org | Vol 7, Issue 8, 2021. | ISO 9001:2015 Certified Journal | 65

Table 1: Sonographic aspects of CLI.

	Nombre	Pourcentage
Formation hypoéchogène et / ou hétérogène avec des contours flous	20	100%
Signes d'atténuation	15	75%
Micro calcifications	4	20%
Epaississement du tissu sous cutané	2	10%
Adénopathies axillaires suspectes	12	60%
Images tissulaires	4	20%

On breast MRI Table 2: MRI aspects of CLI.

	Nombre	Pourcentage
Masse nodulaire unique	6	30%
Lésions multifocales	6	30%
Adénopathies axillaires homolatérales	6	30%
Epaississement des enveloppes cutanées	1	5%
Nodosités diffuses avec infiltration de la graisse	1	5%

Histological verification was done by trust biopsy, which revealed CLI in 100% of the cases, confirmed after study of the operative parts. The in situ component was found in 20% of cases.

The SBR guard was rated at two in 90% of cases.

Hormone receptors were positive in 100% of cases, HER2 was positive in 3 cases or 15%. The ki67 was higher than 20 in 45% of cases.

E-cadherin was tested in nine patients, for which the classical histological examination could not be conclusive, it was negative on all nine specimens.

Only one patient had suspicious pulmonary nodules at the time of diagnosis, 2 others had secondary bone localization. In addition, the extension work-up was negative in the rest of the patients.

For the TNM classification

60% were classified T2, 20% were classified N+, 15% were classified M+.

Surgical treatment was radical in 70% of cases.

17 patients received adjuvant therapy.

Complete remission was observed in 9 patients, 3 were metastatic at diagnosis, 3 are still on adjuvant therapy and 3 have been lost to follow-up.

DISCUSSION

CLI is a rare pathology since it represents only 0.34 to 2.9% of the results of a breast biopsy for all indications^[1], which is the same as the percentage found in our series.

For some studies, the average age is 54.4 years (40-69 years).^[3]

Because of the rarity of lobules in men, only 2 cases of CLI in this sex have been found in the literature, diagnosed because of the histological features and the negativity of E-cadherin. Our series did not find any male cases.

A 2002 case-control study from Sweden identified 5 years of increased breast cancer incidence after the birth of the first child^[4], due to the complexity of remodeling that follows the post-lactational involution period.

As with other protective effects, the age of the mother is important. Women who had their first child at age 30 have been shown to achieve a lower risk than nulliparous women.

Furthermore, the results are inconsistent with the literature, with nulliparity representing only 10%, whereas the multiparity rate is 90%.

In our study, 18 patients had their first child before the age of 30, i.e., a rate of 90% of cases, while only one patient had her first child after the age of 30.

Regarding the use of contraception, a recent study in Italy by Del Pup L. et al found that the relative risk of hormonal contraception is still high and well established.^[5] It is 1.2%, and 70% of our patients have used hormonal contraception for a mean duration of 12.5 years

Regarding the age of menopause, the late age of menopause is associated with an increased risk of breast cancer, due to a longer secretion of estrogens, especially during peri-menopause.^[6-7]

In our series, 13 cases, i.e. 65% of the patients were postmenopausal, 12 of them before the age of 55, and the only one after 55.

****(rf)The time between the appearance of the first clinical symptoms and the first consultation can be more or less long and differs from case to case.

This delay was 7.8 months on average for Khlifi^[14], and 7 months for El Alouani. [15]

As for our patients, they consulted within an average period of 4 months with extremes of 20 days to 24 months, 59% of these patients consulted before 3 months. Comparing our results with those of the literature, we note that our patients consulted within a shorter period of time than those of the other series.

Lobular carcinomas have generally less rich symptomatology than intracanal carcinomas. They are discovered incidentally in 20% of cases. ^[13,44] This could explain its later diagnosis. Autopalpation of a nodule seems to be the most frequent revealing sign. ^[15] This is consistent with our result.

For the majority of authors, lobular carcinoma is often located in the left breast. For Wasif et al^[11] and Molland et al^[46] the tumor is located in the left breast in 50.9% and 51.09% of cases respectively.

CLI is known to be often bilateral compared with other breast cancers. [44,46] This bilaterality may be simultaneous or secondary.

Several authors have found a high incidence of contralateral tumors in patients with CLI. [48-52]

If we consider the tumor location of CLI in the breast according to the different quadrants that can be affected, we note according to several authors that the superiorexternal quadrant is the most often affected.

For Dedes^[52], the CLI is located in the superior-external quadrant in 37% of cases, this rate is 36.7% for Wasif.^[11]

The second location is the retromammary area, followed by the superior-internal quadrant.^[52] In addition, infiltrating lobular carcinoma has a slight tendency to sit in the central region, compared with ductal carcinoma.

Consistent with the literature, our tumors were bilateral in 10% of cases, located at the QSE in 60% of cases.

Regarding tumor size, clinically, a recent study in Shanghai by Yu et al^[57] analyzed 2809 cases of CLI and 48% of the cases had a tumor size greater than 2 cm, thus agreeing with Arpino's results.

In our series, tumor sizes between 2 and 5 cm predominate with a rate of 60%, and a mean tumor size of 4.7 cm.

For lymph node involvement, which is an important element in the evaluation of breast cancer prognosis and influences the choice of treatment, it has been found that lymph node involvement is slightly lower than for invasive ductal carcinomas^[44,57,58], although they are diagnosed at more advanced stages.

As for the stage at diagnosis, in our study, no early-stage (T1) was found, whereas 46 to 52% in the series of Arpino et al^[45] and Molland et al.^[47] A T4 stage was found in 20% of the patients in our series; this rate varies in the literature between 6.5% and 14%. [13,45,47]

On the subject of mammography, it has been reported that the sensitivity of mammography for lobular carcinoma of the breast ranges from 57% to 81% [64,66,67] and the false-negative rate generally ranges from 19% to 43% in the literature. [63,64,68] The single tumor cell base and the frequent absence of reactive stroma account for most "occult" lesions on mammography. Also, because the cells are often distant from the ductal and lobular epithelia, intra luminal necrosis is less common, which explains the lower frequency of micro calcifications.

Table 3 summarizes the different aspects found on mammography compared to our study.

Table 3: Mammographic aspects of CLI.

Etudes	Opacité	micro	Asymétrie focale	Distorsion	Négatifs	Autres
	suspecte(%)	calcifications	de densité	isolée		signes
Evans(78)	60	11	9	20	-	-
Uchiyama(79)	38	20	16	16	2	8
Weinstein(77)	30	-	5	10	48	7
Albayarak, ZK(80)	42	13	29	-	29	-
Hilleren(64)	53	-	4	16	16	7
Le Gal(67)	50	-	19	18	-	12
Notre étude	100	40	-	-	-	25%

It should be noted that when coupled with tomosynthesis, digital mammography significantly increases the detection of CLI (+107%) compared with the detection of CCI (+30%). [84]

The use of ultrasound as an adjunct to mammography has been shown to significantly improve the detection of CLI. Butler^[88] and colleagues examined 81 lesions that were invisible on mammography, and then found that

87.7% of the lesions were readily detectable on ultrasound.

MRI is widely recognized as the most sensitive detection modality in invasive lobular carcinoma: 83-100%, with two prospective studies finding 95 and 97% sensitivity. [69,98]

This sensitivity is superior to other paraclinical examinations: 65 to 98% for clinical examination, 81 to 98% for mammography, 68 to 98% for ultrasound. [62,64,67,68]

The most common morphology on MRI is a mass-like enhancement, with an incidence of 21-95%. [99,100,101]

Well-circumscribed and round forms have also been described. On mammography, this lesion is most often seen as a spiculated mass. According to Schelfout et al. who compared mammographic and MRI images, six masses on MRI were visible as architectural distortion on mammography and two as density asymmetry. In pathology, a single mass with irregular contours is most often found 1011

The majority of other presentations are therefore grouped here. The second most frequently described MRI image typically associated with infiltrating lobular carcinoma is multiple enhancements:

- The lesions observed are either multiple foci connected by linear enhancement (Fig. 38) or clustered enhancement. [100] Histologically, the first type corresponds to a discontinuous tumor with cells in a single file. The second type correlates with small clusters of cells separated by normal breast tissue;
- Regional, ductal, segmental, and diffuse enhancement are also found. [102]

In cases where a mass is not visible on mammography, the MRI lesion is most often a non-mass enhancement. In addition to conventional mammography and ultrasound, the sensitivity of MRI reaches 100%. Breast MRI is strongly recommended by several learned societies in the pre-therapeutic workup of invasive lobular carcinoma for its diagnostic accuracy in estimating lesion size, screening for multifocality, and exploration of the contralateral breast. [102,105,106]

The extension of CLI is peculiar, and this peculiarity has been well demonstrated by the study of Harris et al. [120] who published the ability of CLI to extend to unusual sites: peritoneum, retroperitoneum, and hollow viscera.

Overall, CLI is characterized by diffuse infiltration of these organs, similar to lymphomas. These particular localizations tend to occur late in the metastatic process and may go unnoticed clinically.^[120]

The surgical management, the choice of adjuvant or neoadjuvant treatment is similar to the other histological types of breast cancer. But a poor response to chiropractic therapy from CLIs compared to CCIs is still noteworthy.

Regarding prognostic factors, the particularities of CLI are the advanced age of onset, low percentage of lymphatic metastases despite advanced stage, the less frequent presence of vascular emboli, more frequent expression of hormone receptors, a rare expression of HER2, generally low proliferation index.

The evaluation of the 5-year survival for CLI, according to several studies, is shown in Table 4:

Table 4: Overall survival of invasive lobular carcinoma.

ETUDES	Survie à	Survie à	Survie à 8	Survie à 10	Survie à
ETUDES	1an	5ans	ans	ans	17 ans
Sariego J et al.(231)	94,6%	75%	-	64 ,3%	-
Elston CW et al.(232)	89%	80,5%	67%	_	-
Sastre-Garau J et al.(13)	93%	87%	-	67%	-
Yeatman TJ et al.(76)	95%	77%	-	_	-
Moreno-Elola et al.(196)	89,4%	80,8	65,5%	65%	54,5%

CLI should be monitored similarly to other histological types.

CONCLUSION

The incidence of CLI has increased significantly in recent years, which justifies the knowledge of the particularities of this type of breast cancer. This study has allowed us to highlight the different epidemiological, clinical, anatomical-pathological, therapeutic, and evolutionary particularities.

Emerging technologies such as cDNA genome mapping can further elucidate the molecular differences, allowing for a new strategy in the management of this histological type.

REFERENCES

- 1. Li CI, Anderson BO, Daling JR, Moe RE. Trends in incidence rates of invasive lobular and ductal breast carcinoma. JAMA, 19 mars 2003; 289(11): 1421-4.
- Cangiarella J, Guth A, Axelrod D, Darvishian F, Singh B, Simsir A, et al. Is surgical excision necessary for the management of atypical lobular hyperplasia and lobular carcinoma in situ diagnosed on core needle biopsy. Arch Pathol Lab Med., 2008; 132: 979-83.
- Ansquer, Y., Santulli, P., Colas, C., Jamali, M., Tournigand, C., Duperray, L., Carbonne, B., Néoplasies lobulaires intra-épithéliales: hyperplasie lobulaire atypique et cancer lobulaire in situ. Journal de Gynécologie Obstétrique et Biologie de La

- Reproduction, 2010; 39(2): 91–101. doi:10.1016/j.jgyn.2009.11.005
- Barchielli A, Paci E, Giorgi D. Recent trends of in situ carcinoma of the breast and mammographic screening in Florence area, Italy. Cancer Causes Control., 1999; 10: 313—7.
- 5. Levi F, Te VC, Randimbison L, La Vecchia C. Trends of in situ carcinoma of the breast in Vaud, Switzerland. Eur J Cancer, 1997; 33: 903—6.
- 6. Li CI, Wiss NS, Stanford JL, Daling JR. Hormone replacement therapy in relation to risk of lobular and ductal breast carcinoma in middle-aged women. Cancer, 2000; 88: 2570-7.
- Biglia N, Mariani L, Sgro L, Mininanni P, Moggio G, Sismondi P. Increased incidence of lobular breast cancer in women treated with hormone replacement therapy: implications for diagnosis, surgical and medical treatment. Endocr Relat Cancer, 2007; 14: 549—67.
- 8. Reeves GK, Beral V, Green J, Gathani T, Bull D. Hormonal therapy for menopause end breast cancer risk by histological type a cohort study and meta-analysis. Lancet Oncol, 2006; 7: 910—8. Bibliographie
- 9. Claus EB, Stowe M, Carter D. Breast carcinoma in situ: risk factors and screening patterns. J Natl Cancer Inst, 2001; 93: 1811—7.
- Gill JK, Pre ss MF, Patel AV, Bernstein L. Oral contraceptive use and risk of breast carcinoma in situ (United States). Cancer Causes Control, 2006; 17: 1155—62.
- 11. Wasif, Nabil, Maggard, Melinda A., KO, Clifford Y., et al. Invasive lobularys. ductal breast cancer: a stage-matched comparison of outcomes. Annals of of outcoingy, 2010; 17(7): 1862-1869.
- 12. Kang Wang, Gui-Qi Zhu, Yang Shi, Zhu-Yue Li, Xiang Zhang, Hong-Yuan Li. Long-Term Survival Differences Between T1-2Invasive Lobular Breast Cancer and Corresponding Ductal Carcinoma After Breast-Conserving Surgery: Clinical Breast Cancer, 2018; 19(1): e101-15^a.
- 13. Sastre-Garau X, Jouve M, Asselain B, et al. Infiltrating lobular carcinoma of the breast. Clinicopathologic analysis of 975 cases with reference to data onconservative therapy and metastatic patterns. Cancer, 1996; 77: 113–20.
- 14. Khlifi, A., Ziadi, S., Trimeche, M., et al. Étude clinicopathologique descarcinomes lobulaires du sein dans le Centre tunisien: à propos de 74cas. Journal africain du cancer/African Journal of Cancer, 2011; 3(3): 155-162.
- 15. C. El Alouani, M. Khouchani, A. Benhmidoune, et al. Caractéristiquesclinicopathologiques, thérapeutiques et évolutives du cancer lobulaire du seindans la région de Marrakech. Cancer/Radiothérapie, October 2010; 14(6–7): 639.
- 16. Haque et al.
- 17. Y, Zekioglu O, Erhan Y. Invasive lobular carcinoma of the male breast. Erhan. Can J Surg, Oct, 2006; 49(5): 365-6.

- 18. Rohini B, Singh PA, Vatsala M, Vishal D, Mitali S, Nishant S. Pleomorphic lobular carcinoma in a male breast: a rare occurrence. Patholog Res Int., 2010, Dec 1; 2010: 871369. Bibliographie
- 19. MacMahon B, Cole P, Lin TM, Lowe CR, Mirra AP, Ravnihar B, et al. Ageat first birth and breast cancer risk. Bull WHO, 1970; 43: 209–21.
- 20. Del Pup L, Codacci-Pisanelli G, Peccatori F. BREAST CANCER RISK OF HORMONAL CONTRACEPTION: COUNSELLING CONSIDERING NEW EVIDENCE, Critical Reviews in Oncology / Hematology, 2019.
- 21. Sibbering M, Courtney C-A Management of breast cancer: basic https://doi.org/10.1016/j.mpsur.2019.01.004 principles, Surgery,
- 22. Alexander FE, Roberts MM. The menopause and breast cancer. EpidemiolCommun Health, 1987; 41: 94–100.
- 23. Brinton LA, Schairer C, Hoover RN. Menstrual factors and risk of breastcancer. Cancer Invest, 1988; 6: 245–54.
- 24. Dall, G., Risbridger, G., & Britt, K. Mammary stem cells and parity-induced breast cancer protectionnew insights. The Journal of Steroid Biochemistry and Molecular Biology, 2017; 170: 54–60. doi:10.1016/j.jsbmb.2016.02.018
- 25. Key TJ, Pike MC. The role of estrogens and progestagens in theepidemiology and prevention of breast cancer. Eur J Cancer Clin Oncol, 1988; 24: 29–43.
- 26. Byers T, Graham S, Rzepka T. Lactation and breast cancer: evidence for anegative association in premenopausal women. Am J Epidemiol, 1985; 121: 664–74.
- 27. Henderson BE, Paganini-Hill A, Ross RK. Decreased mortality in users of estrogen replacement therapy. Arch Intern Med., 1991; 151: 75–8.
- C.I. Li, N.S. Weiss, J.L.Stanford and J.R. Daling, Hormone replacementtherapy in relation to risk of lobular and ductal breast carcinoma in middleagedwomen, Cancer, 2000; 88(11): 2570– 2577. Bibliographie
- 29. C.I. Li, B.O. Anderson, P. Porter, S.K. Holt, J.R. Daling and R.E. Moe, Changing incidence rate of invasive lobular breast carcinoma among olderwomen, Cancer, 2000; 88(11): 2561–2569.
- 30. C.L. Chen, N.S. Weiss, P. Newcomb, W. Barlow and E. White, Hormonereplacement therapy in relation to breast cancer, JAMA, 2002; 287(6): 734–741.
- 31. J.R. Daling, K.E. Malone, D.R. Doody, et al. Relation of regimens of combined hormone replacement therapy to lobular, ductal, and otherhistologic types of breast carcinoma, Cancer, 2002; 95(12): 2455–2464.
- 32. 32. Dupont WD, Page DL, Parl FF, Vnencak-Jones CL, Plummer WD, RadosMS and Schuyler PA. Long-term risk of breast cancer in women withfibroadenoma, N Engl J Med., 1994, 331: 10-15.

- 33. C.GohfiB. et al. Familial breast cancer: collaborative reanalysis of individual data from 52 epidemiological studies including 58209womaenwith breast cancer and 101986 women without the disease. Lancet, 2001; 358: 1389-99.
- 34. Lynh HT, Watson P, Conway T. Breast cancer family history as a riskfactor for early onset breast cancer. Breast Cancer Res Treat, 1988; 11: 263–7.
- 35. 35. Claus EB, Risch N, Thompson W. Genetic analysis of breast cancer in the cancer and steroid hormone study. Am J Hum Genet, 1991; 48: 232–42.
- 36. Rosen PP, Martin L, Lesser, et al. Epidemiology of breast carcinomaIII. Relationship of family history to tumor type. Cancer, 1982; 50: 171–9.
- 37. Vakil DV. Histologic and epidemiologic features of breast cancer. Am JEpidemiol, 1977; 106: 249.
- 38. Haagensen CD. Family history of breast carcinoma in women predisposed todevelop breast carcinoma. J Nail Cancer Inst, 1972; 43: 1025-1027. Bibliographie
- Guo, T., Wang, Y., Shapiro, N., & Fineberg, S. Pleomorphic Lobular Carcinoma in Situ Diagnosed by Breast Core Biopsy: Clinicopathologic Features and Correlation With Subsequent Excision. Clinical Breast Cancer, 2018; 18(4): e449–e454. doi:10.1016/j.clbc.2017.10.004
- 40. Gump FE. Lobular carcinoma in situ: pathology and treatment. J CellBiochem, 1993; 17G: 53–8.
- 41. Rosen PP, Lieberman PH, Braun DW, Kosloff C, Adair F. Lobular carcinomain situ of the breast.Detailed analysis of 99 patients with average follow-upof 24 years.
- 42. Page DL, Kidd TE, Dupont WD, Simpson JF, Rogers LW. Lobular neoplasia of the breast: higher risk for subsequent invasive cancer predicted by more extensive disease. Hum Pathol, 1991; 22: 1232–9.
- 43. Gomes, Douglas S., Débora, B., Porto, Simone S., et al. Lobular neoplasia: frequency and association with other breast lesions. Diagn Pathol, 2011; 6: 74.
- 44. Arpino, Grazia, Bardou, Valerie J., Clark, Gary M., et al. Infiltrating lobularcarcinoma of the breast: tumor characteristics and clinical outcome.Breast Cancer Res., 2004; 6(3): 149-R156.
- 45. Espié, M., Hocini, H., Cuvier, C., et al. Cancer lobulaire infiltrant du sein:particularités diagnostiques et évolutives. Gynécologie obstétrique & fertilité, 2006; 34(1): 3-7.
- 46. Molland JG, Donnellan M, Janu NC, et al Infiltrating lobularcarcinoma: a compar son of diagnosis, management and outcome withinfiltrating duct carcinoma. Breast, 2004; 13: 389–96.
- 47. Cao, A.-Yong, Huang, Liang, WU, Jiong, et al. Tumor characteristics andthe clinical outcome of invasive lobular carcinoma compared to infiltratingductal carcinoma in a Chinese population. World Journal of Surgical Oncology, 2012; 10(1): 152. Bibliographie
- Fortunato, Lucio, Mascaro, Alessandra, Poccia, Igor, et al. Lobular breastcancer: same survival and local

- control compared with ductal cancer, butshould both be treated the same way? analysis of an institutional databaseover a 10-year period. Annals of surgical oncology, 2012; 19(4): 1107-1114.
- 49. M.L. Lesser, P.P. Rosen and D.W. Kinne, Multicentricity and bilaterality ininvasive breast carcinoma, Surgery, 1982; 91: 234–240.
- 50. P.L. Horn and W.D. Thompson, Risk of contralateral breast cancer.
- 51. Associations with histologic, clinical, and therapeutic factors, Cancer, 1988; 62: 412–424.
- 52. M.J. Silverstein, B.S. Lewinsky, J.R. Waisman et al. Infiltrating lobularcarcinoma. Is it different from infiltrating duct carcinoma? Cancer, 1994; 73: 1673–1677.
- 53. DEDES, Konstantin J. et FINK, Daniel. Clinical presentation and surgicalmanagement of invasive lobular carcinoma of the breast.Breast disease, 2008; 30(1): 31-37.
- A.P. Polednak. Bilateral synchronous breast cancer: a population-basedstudy of characteristics, method of detection, and survival, Surgery, 2003; 133: 383– 389.
- 55. M. Intra, N. Rotmensz, G. Viale et al. Clinicopathologic characteristics of 143 patients with synchronous bilateral invasive breast carcinomas treated in single institution, Cancer, 2004; 101: 905–912.
- K. Goldflam, K.K. Hunt, J.E. Gershenwald et al. Contralateral prophylacticmastectomy. Predictors of significant histologic findings, Cancer, 2004; 101: 1977–1986. 110. B.C. Pestalozzi, D. Zahrieh,
- 57. Yu, T.-J., Liu, Y.-Y., Hu, X., & Di, G.-H. (2018). Survival following breast-conserving therapy is equal to that following mastectomy in young women with early-stage invasive lobular carcinoma. European Journal of Surgical Oncology.doi:10.1016/j.ejso.2018.06.026 Bibliographie
- 58. Mersin H, Yildirim E, Gulben K & Berberoglu U Is invasive lobularcarcinoma different form invasive ductal carcinoma? Euuropean Journal ofSurgical Oncology, 2003; 29: 390–395.
- 59. Korhonen T, Huhtala H & Holli K. A comparison of the biological and clinical features of invasive lobular and ductal carcinomas of the breast. Breast Cancer Research and Treatment, 2004; 85: 23–29.
- Liu, Y. L., Choi, C., Lee, S. M., Zhong, X., Hibshoosh, H., Kalinsky, K., & Connolly, E. P. Invasive Lobular Breast Carcinoma: Pleomorphic Versus Classical Subtype, Associations and Prognosis. Clinical Breast Cancer, 2018; 18(2): 114– 120. doi:10.1016/j.clbc.2017.06.006
- Da Ros, L., Moretti, A., Querzoli, P., Pedriali, M., Lupini, L., Bassi, C.Frassoldati, A. (2018). HER2-Positive Lobular Versus Ductal Carcinoma of the Breast: Pattern of First Recurrence and Molecular Insights. Clinical Breast Cancer. doi:10.1016/j.clbc.2018.04.006.

- 62. Tardivon, A., Athanasiou, A., Ollivier, L., & Neuenschwander, S. Mise au point sur la place de l'IRM dans le bilan initial du cancer du sein localisé. Gynécologie Obstétrique & Fertilité, 2007; 35(5): 457–463. doi:10.1016/j.gyobfe.2007.03.004
- 63. Helvie MA, Paramagul C, Oberman HA, Adler DD. Invasive lobularcarcinoma: imaging features and clinical detection. Invest Radiol, 1993; 3: 202-7.
- 64. Krecke KK, Gisvold JJ. Invasive lobular carcinoma of the breast:mammographics findings and extent of disease at diagnosis in 184patients. AJR, 1993; 161: 957-60.
- 65. Hilleren DJ, Andersson IT, Lindholm K, Linnell FS. Invasivelobularcarcinoma: mammographic findings in a 10-year experience. Radiology, 1991; 178: 149-54. Bibliographie
- 66. White JR, Gustavson GS, Wimbish K, Ingold JA, Lucas RJ, Levine AJetal. Conservative surgery and radiation therapy for infiltratinglobularcarcinoma of the breast. The role of preoperative mammograms inguiduing treatment. Cancer, 1994; 74: 640-7.
- 67. Paramagul CP, Helvie MA, Adler DD. Invasive lobular carcinoma:sonographic appearance and role of sonography in improving diagnosticsensitivity. Radiology, 1995; 195: 231–234.
- 68. Le Gal M, Ollivier L, Asselain B, et al. Mammographic features of 455invasive lobular carcinomas. Radiology, 1992; 185: 705–708.
- 69. Gisvold JJ. Imaging of the breast: techniques and results. Mayo Clin Proc, 1990; 65: 56–66.
- 70. Boetes C, Veltman V, Van Die L et al. The role of MRI in invasive lobularcarcinoma. Breast Cancer research and treatment, 2004; 86: 31-7.
- Lanyi M. Mammography: diagnostic and pathological analysis. Springer, 2003.
- 72. Michael, M., Garzoli, E., et Reiner, C. S. Mammography, sonography and MRI for detection and characterization of invasive lobular carcinoma of thebreast. Breast disease, 2008; 30(1): 21-30.
- 73. Lanyi M. Mammography: diagnostic and pathological analysis. Springer, 2003; 73: Tot T.
- 74. The diffuse type of invasive carcinoma of the breast: morphology and prognosis. Virchows arch, 2003; 443: 718-24.
- 75. Harvey J, Fechner R, Moore M et al. Apparent ipsilateral decrease in breastsize at mammography: a sign of infiltrating carcinoma. Radiology, 2000; 214: 883-9. Bibliographie
- 76. Weinstein S, Greenstein Orel S, Reynolds C et al. MR imaging of the breastin patients with invasive lobular carcinoma. AJR, 2001; 176: 339-406.
- 77. Yeatman TJ, Cantor AB, Smith TJ. Tumor biology of infiltrating lobularcarcinoma. Implications management. Ann Surg, 1995; 222(4): 549–61.
- 78. Weinstein SP, Orel SG, Heller R, et al. MR imaging of the breast in patientswith invasive lobular carcinoma. AJR Am J Roentgenol, 2001; 176: 399-406
- Evans WP, Warren Burhenne L, Laurie L et al. Invasive lobular carcinoma of the breast:

- mammographic characteristics and computer-aided detection. Radiology, 2002; 225: 182-9.
- 80. Uchiyama, Nachiko, et al. Radiographic features of invasive lobular carcinoma of the breast." Radiation medicine, 2001; 19.1: 19.
- 81. Albayrak, Zeynep Kırkalı, et al. Invasive lobular carcinoma of the breast: mammographic and sonographic evaluation." Diagn Interv Radiol, 2011; 17.3: 232-238.
- 82. 81. Chamming's F, et al. Cancers lobulaires infiltrants: imagerie conventionnelle et gestes interventionnels. Imagerie de la Femme, 2017.
- 83. Partyka L, Lourenco AP, Mainiero MB. Detection of mammographically occult architectural distortion on digital breast tomosynthesis screening: initial clinical experience. AJR Am J Roentgenol, 2014; 203(1): 216-22.
- 84. Johnson K, Sarma D, Hwang ES. Lobular breast cancer series: imaging. Breast Cancer Res., 2015; 17: 94.
- 85. Friedewald SM, Rafferty EA, Rose SL, Durand MA, Plecha DM, Greenberg JS, et al. Breast cancer screening using tomosynthesis in combination with digital mammography. JAMA, 2014; 311(24): 2499—507. Bibliographie
- 86. Mariscotti G, Durando M, Houssami N, Zuiani C, Martincich L, Londero V, et al. Digital breast tomosynthesis as an adjunct to digital mammography for detecting and characterising invasive lobular cancers: a multi-reader study. Clin Radiol, 2016; 71(9): 889-95.
- 87. Chamming's F, Kao E, Aldis A, Ferré R, Omeroglu A, Reinhold C, et al. Imaging features and conspicuity of invasive lobular carcinomas on digital breast tomosynthesis. Br J Radiol, 2017; 90(1073): 20170128.
- 88. Grubstein A, Rapson Y, Morgenstern S, Gadiel I, Haboosheh A, Yerushalmi R, et al. Invasive lobular carcinoma of the breast: appearance on digital breast tomosynthesis. Breast Care, 2016; 11(5): 359-62.
- 89. Butler R, Venta LA. Sonographic evaluation of infiltrating lobularcarcinoma. AJR, 1999; 172: 325-30.
- 90. Skaane P, Skjorten F. Ultrasonographic evaluation of invasive lobularcarcinoma. Acta Radiol, 1999; 40: 369–75.
- 91. Berg WA. Supplemental screening sonography in dense breasts. Radiol ClinNorth Am, 2004; 42(5): 845-51. vi.
- 92. Mesurolle B, Mignon F, Ariche-Cohen et al. Invasive infra centimetricbreast lobular carcinoma: features. J Radiol, 2003; 84: 147-151. ultrasonographic
- 93. Berg WA, Blume JD, Cormack JB et al. Operator dependence of physician performed whole-breast US: lesion detection and characterization. Radiology, 2006; 241(2): 355-65.
- 94. Moon WK, Noh DY, Im JG. Multifocal, multicentric, and contralateralbreast cancers (Bilateral wholebreast US in the preoperative

- evaluation of patients). Bibliographie Radiology, 2002; 224: 569–576.
- 95. Muttarak, Malai, Sangchan, Sarawadee, Kongmebhol, Pailin, et al. Mammographic and ultrasonographic features of invasive lobularcarcinoma: a review of 16 patients. Biomedical Imaging and Intervention Journal, 2010; 6(3): e21.
- 96. Selinko VL, Middleton LP, Dempsey PJ. Role of sonography in diagnosing and staging invasive lobular carcinoma. J Clin Ultrasound, 2004; 32: 323–32.
- 97. 96.Kuhl CK, Schrading S, Leutner CC, et al. Mammography, breast ultrasound, and magnetic resonance imaging for surveillance of women at high familialrisk for breast cancer. J Clin Oncol, 2005; 23: 8469–76.
- 98. Sardanelli F, Podo F, D'Agnolo G, et al. Multicenter comparativemultimodality surveillance of women at geneticfamilial high risk for breastcancer (HIBCRIT study): Interim results. Radiology, 2007; 242: 698–715.
- 99. Berg WA, Gutierrez L, NessAiver MS, Carter WB, Bhargavan M, Lewis RS, et al. Diagnostic accuracy of mammography, clinical examination, US, and MR imaging in preoperative assessment of breast cancer. Radiology, 2004; 233(3): 830—49.
- 100.Fabre Demard N, Boulet P, Prat X, Charra L, Lesnik A, Taourel P. [Breast MRI in invasive lobular carcinoma: diagnosis and staging]. J Radiol, 2005; 86(9 Pt 1): 1027—34.
- 101. Schelfout K, Van Goethem M, Kersschot E, Colpaert C, Schelfhout AM, Leyman P, et al. Contrast-enhanced MR imaging of breast lesions and effect on treatment. Eur J Surg Oncol, 2004; 30(5): 501—7.
- 102.Qayyum A, Birdwell RL, Daniel BL, Nowels KW, Jeffrey SS, Agoston TA, et al. MR imaging features of infiltrating lobular carcinoma of the breast: histopathologic correlation. AJR Am J Roentgenol, 2002; 178(5): 1227—32. Bibliographie.
- 103.Mann RM, Hoogeveen YL, Blickman JG, Boetes C. MRI compared to conventional diagnostic work-up in the detection and evaluation of invasive lobular carcinoma of the breast: a review of existing literature. Breast Cancer Res Treat, 2008; 107(1): 1-14
- 104.Rodenko GN, Harms SE, Pruneda JM, Farrell Jr RS, Evans WP, Copit DS, et al. MR imaging in the management before surgery of lobular carcinoma of the breast: correlation with pathology. AJR Am J Roentgenol, 1996; 167(6): 1415—9.
- 105.Yeh ED, Slanetz PJ, Edmister WB, Talele A, Monticciolo D, Kopans DB. Invasive lobular carcinoma: spectrum of enhancement and morphology on magnetic resonance imaging. Breast J., 2003; 9(1): 13—8.
- 106.D'Orsi CJ, Mendelson SE, Morris EBEA. ACR BI-RADS Atlas. Breast imaging reporting and data

- system. VA American College of Radiology: Reston, 2013.
- 107. Sardanelli F, Boetes C, Borisch B, Decker T, Federico M, Gilbert FJ, et al. Magnetic resonance imaging of the breast: recommendations from the EUSOMA working grup. Eur J Cancer, 2010; 46(8): 1296—316.
- 108. Francis A, England DW, Rowlands DC, Wadley M, Walker C, Bradley SA. The diagnosis of invasive lobular breast carcinoma. Does MRI have a role? Breast, 2001; 10(1): 38—40.
- 109.Munot K, Dall B, Achuthan R, Parkin G, Lane S, Horgan K. Role of magnetic resonance imaging in the diagnosis and single-stage surgical resection of invasive lobular carcinoma of the breast. Br J Surg, 2002; 89(10): 1296—301.
- 110.Kepple J, Layeeque R, Klimberg VS, Harms S, Siegel E, Korourian S, et al. Correlation of magnetic resonance imaging and pathologic size of infiltrating lobular carcinoma of the breast. Am J Surg, 2005; 190(4): 6237. Bibliographie
- 111. Parvaiz MA, Yang P, Razia E, Mascarenhas M, Deacon C, Matey P, et al. Breast MRI in invasive lobular carcinoma: a useful investigation in surgical planning? Breast J., 2016; 22(2): 143—50.
- 112.McGhan LJ, Wasif N, Gray RJ, Giurescu ME, Pizzitola VJ, Lorans R, et al. Use of preoperative magnetic resonance imaging for invasive lobular cancer: good, better, but maybe not the best? Ann Surg Oncol, 2010; 17(3): 255—62.
- 113.Mann RM, Loo CE, Wobbes T, Bult P, Barentsz JO, Gilhuijs KG, et al. The impact of preoperative breast MRI on the re-excision rate in invasive lobular carcinoma of the breast. Breast Cancer Res Treat, 2010; 119(2): 415—22.
- 114.Lobbes MB, Vriens IJ, van Bommel AC, Nieuwenhuijzen GA, Smidt ML, Boersma LJ, et al. Breast MRI increases the number of mastectomies for ductal cancers, but decreases them for lobular cancers. Breast Cancer Res Treat, 2017; 162(2): 353—64.
- 115.Kneeshaw PJ, Turnbull LW, Smith A, Drew PJ. Dynamic contrast enhanced magnetic resonance imaging aids the surgical management of invasive lobular breast cancer. Eur J Surg Oncol, 2003; 29(1): 32—7.
- 116.Bedrosian I, Mick R, Orel SG, Schnall M, Reynolds C, Spitz FR, et al. Changes in the surgical management of patients with breast carcinoma based on preoperative magnetic resonance imaging. Cancer, 2003; 98(3): 468—73.
- 117. Seror, J. Y., Antoine, M., Scetbon, F., et al. Apport des macrobiopsiesstéréotaxiques par aspiration dans la stratégie de prise en charge desmicrocalcifications mammaires: première série prospective de 115cas. Gynécologie obstétrique & fertilité, 2000; 28(11): 806-819. Bibliographie.
- 118.Mayras, C. et Doutriaux-dumoulin, I. Biopsie mammaire assistée paraspiration: L'expérience des

- CRLCC paul papin (Angers) et RenéGauducheau (Nantes). Le Sein, 2001; 11(1-2): 133-143.
- 119.Kinkel, Karen et Tardivon, Anne. Directive européenne sur l'interventionnelmammaire: version française de la Société européenne d'imagerie du sein(EUSOBI). Imagerie de la Femme, 2008; 18(2): 83-88.
- 120. CHopier, J., Antoine, M., Duffaut, C., et al. Lésions infracliniques mammaires: corrélations radiopathologiques sur les pièces d'exérèsechirurgicale. Intérêt pour le choix des techniques d'exérèse a minima. Gynécologie obstétrique & fertilité, 2000; 28(12): 888-895.
- 121.CHAN A, PINTILIE M, VALLIS K, GIROURD C, GOSS P. Breast cancer in women ≤35 years: review of 1002 cases from a single institution. Ann Oncol 2000; 11: 1255 62.

www.wjpls.org Vol 7, Issue 8, 2021. ISO 9001:2015 Certified Journal 73