**Research Artícle** 

# **World Journal of Pharmaceutical and Life Sciences** <u>WJPLS</u>

www.wjpls.org

SJIF Impact Factor: 6.129

# CYTO-ARCHITECTURAL DISPOSITION OF THE CEREBRAL CORTEX OF ADULT WISTER RATS TREATED WITH SAMIN YOGURT.

**Uloneme Godwin Chinedu\*** 

Department of Anatomy and Neurobiology, Faculty of Basic Medical Sciences, Imo State University Owerri, Imo State, Nigeria.

**Corresponding Author: Uloneme Godwin Chinedu** Department of Anatomy and Neurobiology, Faculty of Basic Medical Sciences, Imo State University Owerri, Imo State, Nigeria.

Article Received on 18/03/2021

Article Revised on 08/04/2021

Article Accepted on 28/04/2021

# ABSTRACT

**Background:** Yogurt is a diary food product produced by lactic acid bacteria in fermentation of milk. It is the most widely used fermented milk in the western world and many other countries, including Nigeria. **Purpose:** The study was done to investigate, and possibly determine the effect of yogurt on the cerebral cortex of adult wister rats. **Method:** Twenty four adult wister rats weighing between 180 and 200g housed kept in six separate cages labeled A, B, C, and D respectively and housed in Anatomy and Nuerobiolody Department, Imo State University, Owerri were used for the study. Each cage contained four female rats that were allowed free access to the normal rat chow and water. Group A that served as the control group was served only water and rat chow. Group B was administered 25000mg/kg body weight of yogurt; group C received 5000mg/kg body weight of the product, while group D received 10,000mg/kg body weight of samin yogurt. The yogurt administration to the different rat groups was done by oral intubation twice daily (9am and 6pm). At the end of the four week experimental period, the rats were anaesthetized in chloroform vapour and the brains were excised and preserved for histological analysis. **Results:** Histological analysis of the cerebral cortex of the brain showed that there was no noticeable effect of samin yogurt on the cyto-architectural disposition of the cerebral cortex of the rats treated with varying doses of the product.

KEYWORDS: Cerebral cortex, brain, samin yogurt, wister rats.

# INTRODUCTION

Yogurt is said to be the most widely used fermented milk in the western world, where it is described as the bacterial curdling of milk, produced with the use of specific bacteria (Robins, 1980).

Yogurt is a fermented dairy product obtained through anaerobic fermentation of lactose in milks by relevant microorganisms, most of which are classified as probiotic (Tull, 1996). The nutritional composition of yogurt include proteins, Vitamins (such as B2 and B12), minerals (such as Calcium, Zinc, Potasium, Magnesium) and fat. The conversion of lactose into lactic acid gives yogurt its characteristic gel-like texture (Braing, 2005; Elson and Hass 2005). In its production, lactose in evaporated whole milk, skimmed milk or fresh cow's milk is converted into lactic acid by a symbiotic bacterial culture of streptococcus thermophilus and lactobacillus bulgaricus growing at temperatures in the range of 40-45<sup>oC</sup> (Wood, 1985). According to Sanful (2009), many Ghanaians consume yogurt as a snack or as a pro-biotic food drink to acid digestion and to re-establish a balance

within the intestinal microflora. It is preferred over milk as it contains lactic acid that is readily digested as compared to lactose contained in unfermented milk, and more importantly, being a natural drink with flesh, acidulated taste and addictive flavour, it has proplylactic and therapeutic properties (Roissart and Luquet, 1994). In their work, Flynn and Cashman (1997) reported that about 30-45% of total phosphorus intake of Western countries is derivable from yogurt. Fermandes et al (1987) advocated use of yogurt in the prevention and treatment of gastrointestinal disorders, management of lactose intolerance and hypercholesterolaemia and even prevention of neoplastic diseases (Fermandes and Shahani, 1990; Colombel et al, 1987). Since yogurt is now produced in most countries of the world (Nigeria inclusive), with its quality being determined by the type of milk used in the manufacturing process, additives present in the product and manufacturing practices and conditions (Banczar et al, 2002), a study of its effect on the microarchitecture of the cerebral cortex of the brain is deemed necessary. The 2-3mm thick cerebral cortex constitutes the outer covering of the gray matter over the hemispheres. The cortex has areas that directly receive

sensory inputs, such as hearing, vision, somatic sensations and production of limb movements, even as other areas are important in more complex cortical functions like memory, creativity, judgment, language, emotion, abstraction and attention (Swenson, 2006): the essentiality of the activities and functions of the cerebral cortex in maintaining the overall well being of the body can therefore not be overemphasized. This study was therefore designed to investigate the effect of yogurt on the brain cerebral cortex.

#### MATERIALS AND METHODS

**Experimental Animals:** Twenty four female wister rats weighing between 180-220 grammes, and of 8-9 weeks old were used for the study. The animals which were bred in the animal house of the Anatomy and Neurobiology Department of Imo State University Owerri, Nigeria were divided into four groups and placed in separate cages labeled A, B, C and D respectively. The rats which were six in their respective cages were fed ad libitum with rat feed and water. The group A rats that served as the control group received only water and normal rat feed, while the test animals |(Group B, C, and D) were administered varying doses of the yogurt sample twice daily (9am and 6pm) for twenty eight days.

**Procurement of Samin Yogurt:** The yogurt (a product of Samin Foods) was purchased from a popular supermarket in Owerri, Imo State Nigeria.

Administration of the Yogurt: Through oral intubation the rats in group B were administered 2500mg/kg body weight of the yogurt sample while group C rats received 5000mg/kg body weight of the sample. The group D rats were treated with the highest dose of 10,000mg/kg body weight. The entire treatment lasted for twenty eight days.

**Collection of Sample**(brain tissue): Some twelve hours after the last treatment, the different animal groups were taken to the neuroanatomy laboratory and sacrificed by servical dislocation, one after the other. The organ of interest (brain tissue) was then excised and preserved in 10% normal saline for histological investigations.

**Histological processing:** This was done in the histology laboratory of the department of Anatomy where the processed and stained sections were viewed under the microscope and photomicrographs were taken for evaluation.



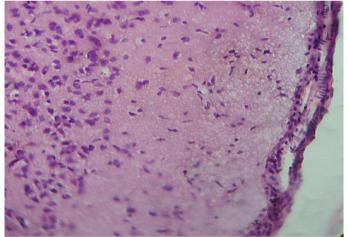

Plate I: Photomicrograph of brain tissue from group A (control) showing normal cerebral cortex (×400 H & E stain).

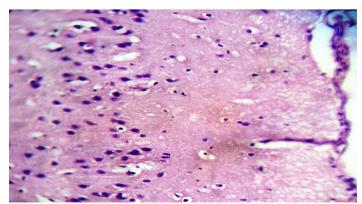

Plate II: Photomicrograph from group B showing normal cytoarchitectural disposition of the cerebral cortex.

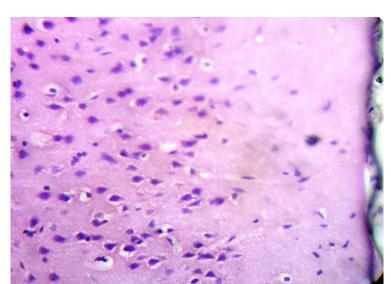

Plate III: Photomicrograph from group C showing normal cytoarchitectural disposition of the cerebral cortex.

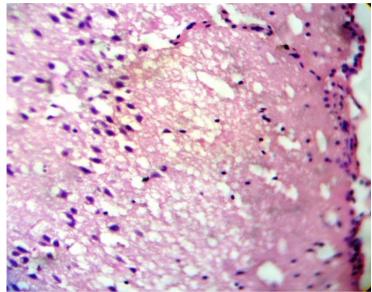

Plate IV: Photomicrograph from group D showing a seemingly normal cytoarchitectueral disposition of the cerebral cortex.

# DISCUSSION

On probing the appropriately stained thin sections of the cerebral cortex of the group A rats under the microscope, and as shown on plate I, the several distinct layers could be deciphered and the nerve cell bodies were unmistakably noticed. A result very similar to that of group A was obtained when the photomicrograph of the group B rats was studied. All the histologic features characteristic of a normal cerebral cortex were intact. Surprisingly, the cytoarchitectural disposition of the cerebral cortex of the group C and D rats as shown on their respective photomicrographs were all normal and quite similar to that of the control group. No form of histological or structural anomaly was noticed in any of the groups treated with the varying doses of the samin vogurt. It could therefore be deduced that samin vogurt may be good for the overall well being of the cerebral cortex of the brain.

### CONCLUSION

Consumption of samin yogurt, even at large quantities may not be harmful to the cerebral cortex of the brain. Instead it may serve well for the overall well-being of the cerebral cortex, especially in adult wister rats.

#### REFERENCES

- 1. Belewu, M.A., Belewu K.Y., and Bamidele R.A. Cyper-coconut yoghurt: preparation, composition and organoleptie qualities. Partisan *Journal of food science and technology*, 2010; 1(1): 010-072.
- Beniwal, R.S., Vincent C.A., Lenot., Sudhir N., Thomas F.I; Rauf A.C and Usman A.A; "A Randomized trial of yogurt for prevention of Antibiotic- associated Diarrhea", Digestive Diseases and science, 2003; 48: 10:2077-2082 (October, 2003) doi:10.1023/A:1026/55 328638.

- 3. Brainy dictionary (2005). Online www- brainy dictionary. com/milk. 190115.
- Crane NT, Wilson DB, Cook A, Lewis CJ, Yetley EA, Rader JI. *Evaluating food fortification options:* general principles revisted with folic acid. Am J Pub Health, 1995; 85(5): 660-6.
- 5. David B. Fankhauser, yogurt making illustrated by professor of Biology and Chemistry U.C. Clermont collage Batavia OH, 2003; 45/03.
- Danaei G, Ding EL, Mozaffarian D, Taylor B, Rehm J, Murray CJ, et al. *The Preventable Causes of Death in the United States: Comparative Risk Assessment of Dietary, Lifestyle, and Metabolic Risk Factors.* PLoS Med, 2009; 6(4): e1000058. doi:10.1371/journal.pmed.1000058.
- 7. Dietz WH, Scanlon KS. Eliminating the use of partially hydrogenated oil in food production and preparation. JAMA, 2012; Jul 11; 308(2): 143-4.
- 8. Elson, M and Hass, M.D Dairy products online www. health. net /Scr Lartich asp?, 2005.
- 9. Employees of the Office of Foods or the Office of Food Additive Safety of the U.S. Food and Drug Association.
- 10. Gladson Nutrition Database. Available at http://www.gladson.com/our-services/nutrition-database. [Accessed on September 26, 2012.
- 11. Ghanson, M.A. The use of tiger nut (Cyperus esculentus), cow milk, and their composite as substrates for yogurt production. HND Dissertation, Cape coast polytechnic, Cape coats, Ghana, 2008.
- 12. Helferich, W. and Westhoff D., Yogurt: All About It, 1980.
- Holden, Joanne, USDA Monitors Levels of Added Sodium in Processed and Prepared Foods, Presentation at the 36th National Nutrient Databank Conference, Empowering Consumers through Advances in Food Composition, March 25-28 Houston, TX, Available at www.nutrientdataconf.org/pastconf/NDBC36/2-4\_Holden\_NNDC2012.pdf. [Accessed on Dec 9, 2012.], 2012.
- Ihekoonye, A, and Ngoody P.O. Integrated food science and technology for the Tropics Macmillan Publishers Ltd, 1985.
- 15. Kinsella, J. E. Functional properties of protein foods; A survey, Critical Review in Food Science and Nutrition, 1976; 228: 23 0-234.
- Kirfich IA, Solovieva NV, Leikhter SN, Shidakova NA, Lebedeva OV, Sidorov PI Probiotics restore bowel flora and improve liver enzymes in human alcohol-induced liver injury: A pilot study. Alcohol, 2008; 42: 675-682.
- 17. Kolars, J.C. yogurt an autodigestiny source of lactose. N. Engl. J med, 1984; 310: 1-3.
- Kosikowski F.V. Cheese and fermented milk foods, published by Kosikowski F.V. and Associates, New York, 1982; 1-711.